頭蓋骨のポイント

- 頭蓋の成立ち
- 内頭蓋底
- 外頭蓋底
- 蝶形骨
- 側頭骨
- 上顎骨
- 下顎骨



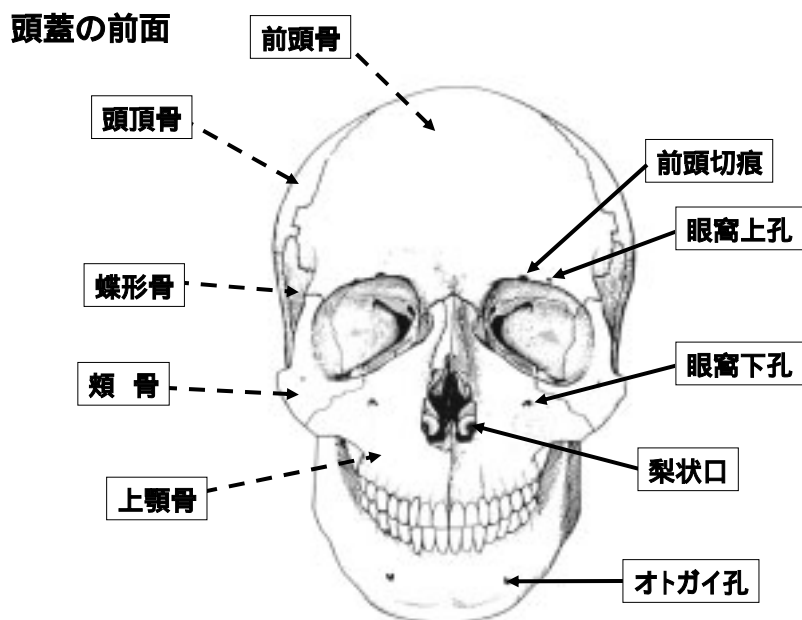

眼窩(右側)



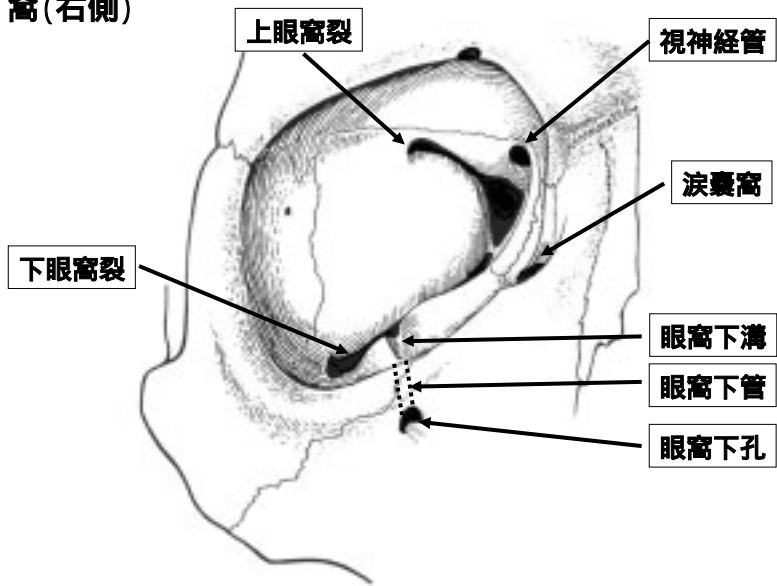

側面



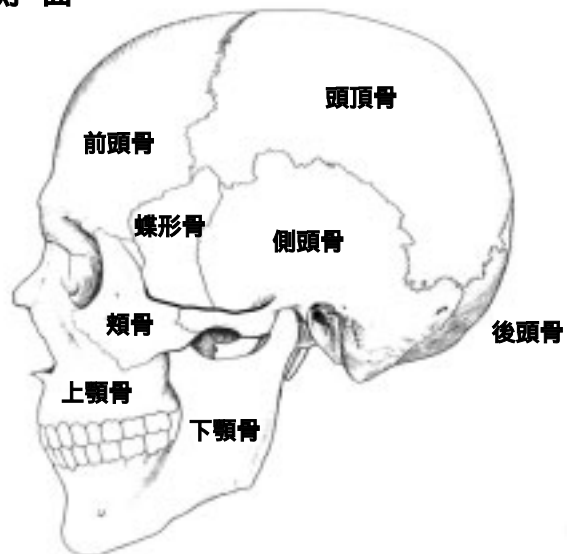

側頭窩と側頭下窩



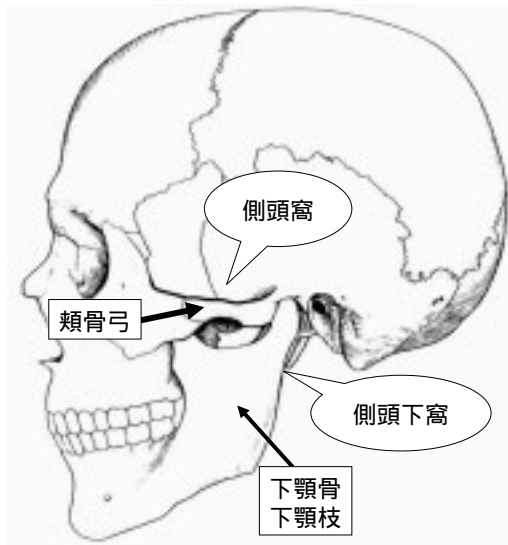

側頭下窩



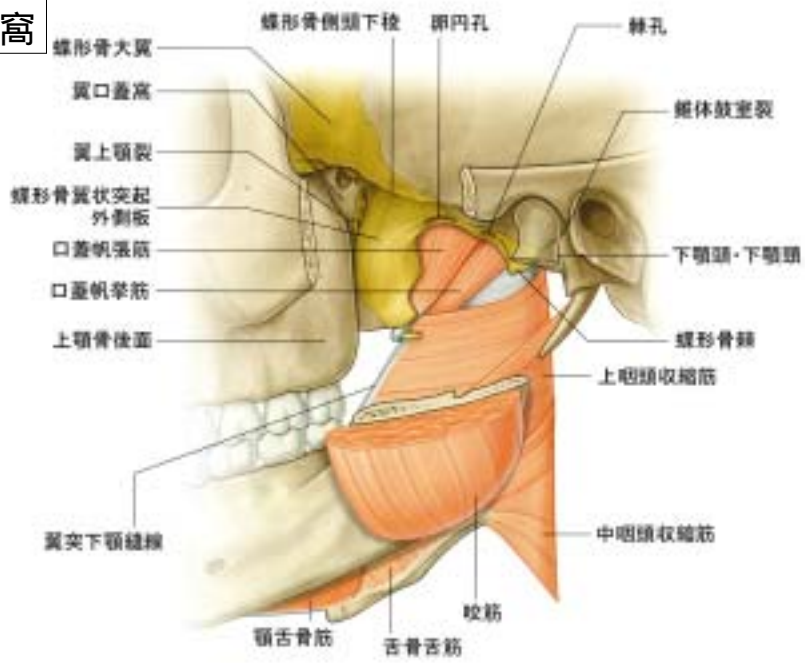

側頭下窩での下顎神経の分枝



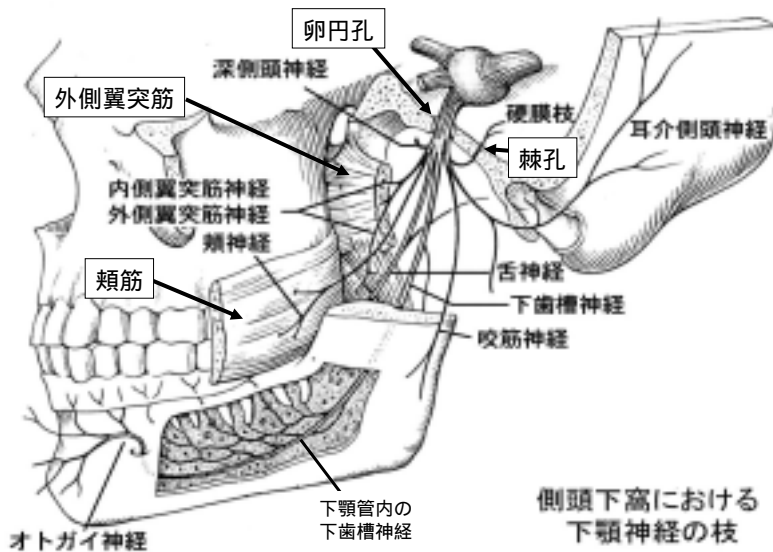

側頭下窩における顎動脈の分枝



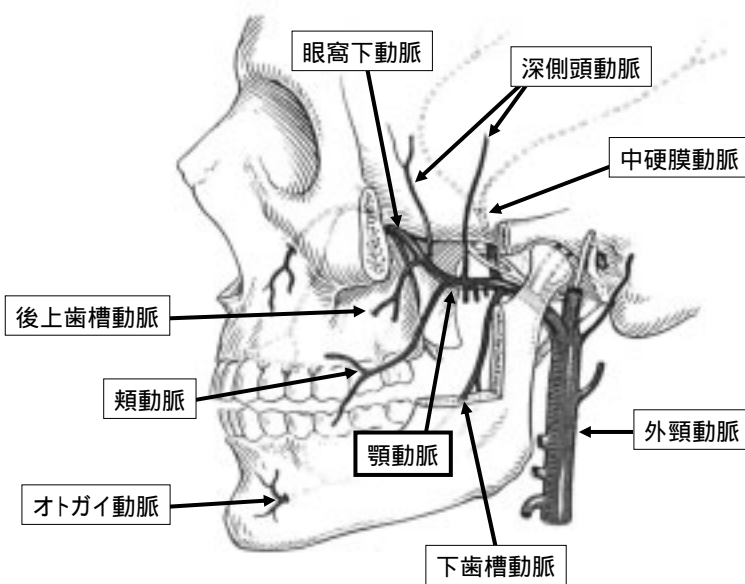

翼口蓋窩



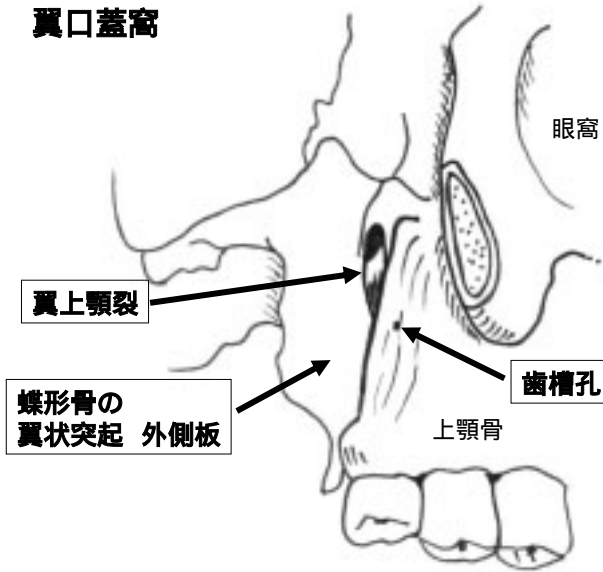

翼口蓋窩との交通路



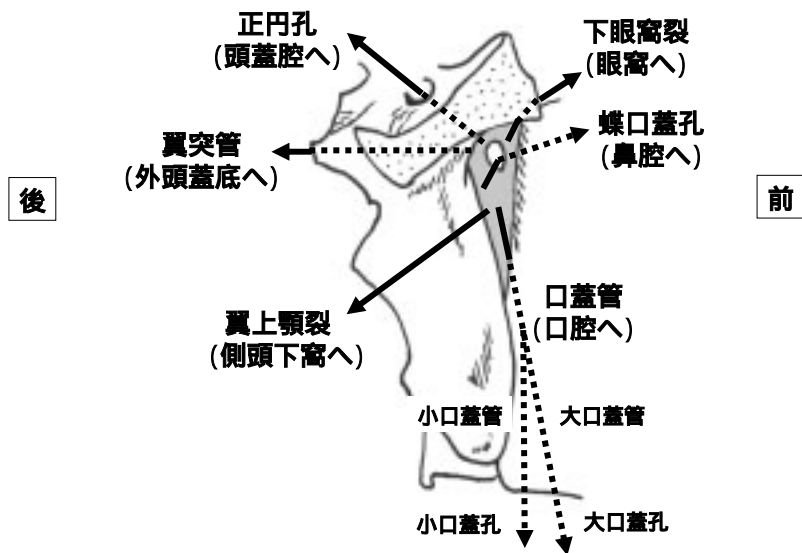

翼口蓋窩における上顎神経と顎動脈の分枝



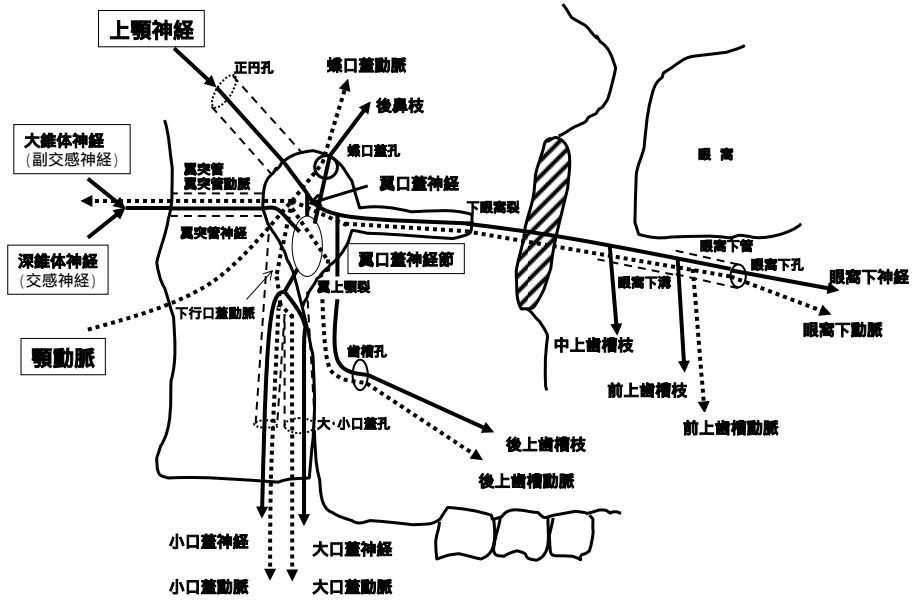

頬骨弓



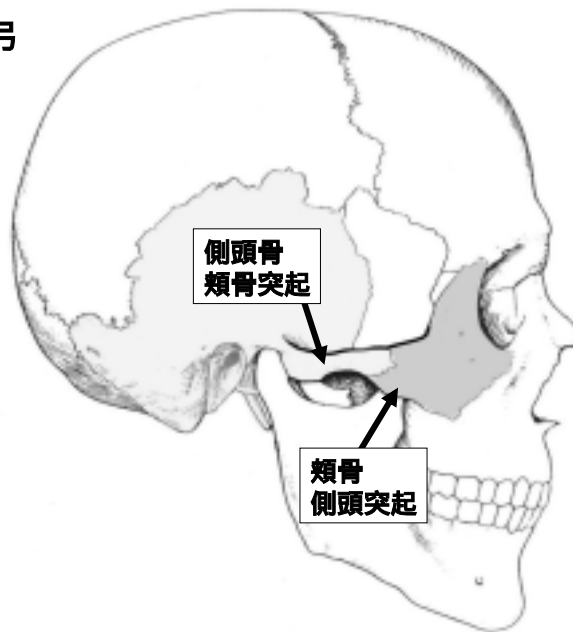

顎関節の構成



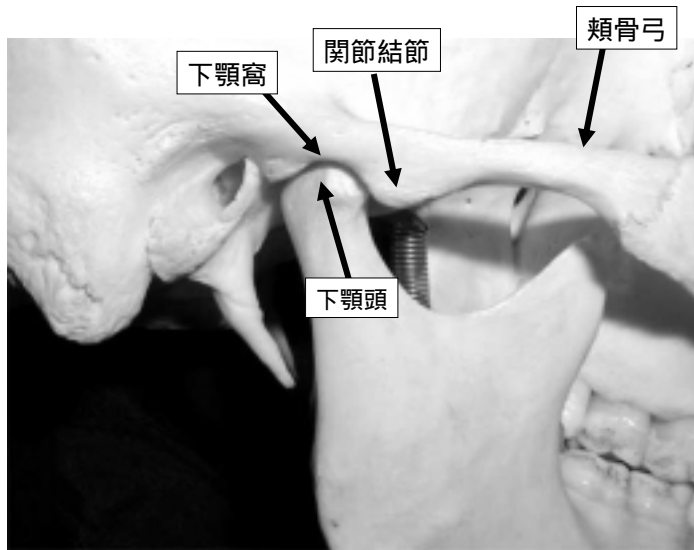

顎関節(右側)



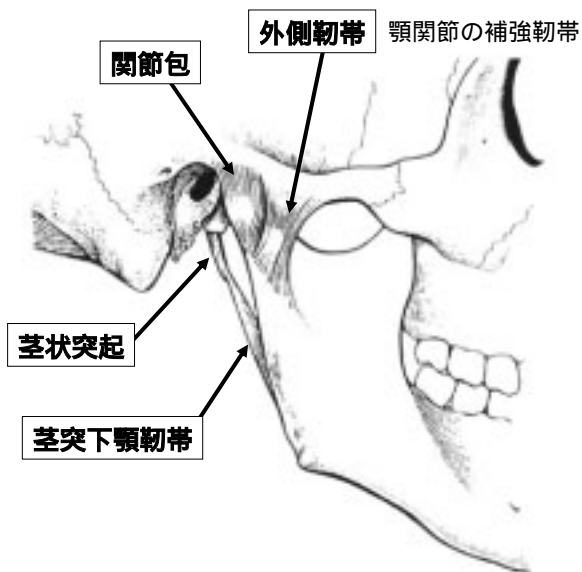

顎関節の副韧带



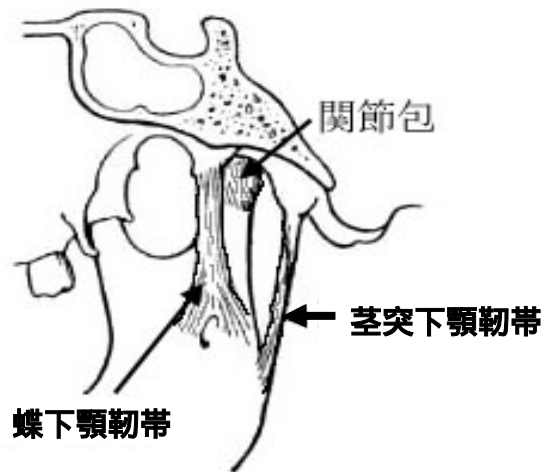

内側からみた図

茎状突起に付着するもの

- 茎突舌筋
- 茎突舌骨筋
- 茎突咽頭筋
- 茎突下顎韧带
- 茎突舌骨韧带

茎突舌骨靭帯



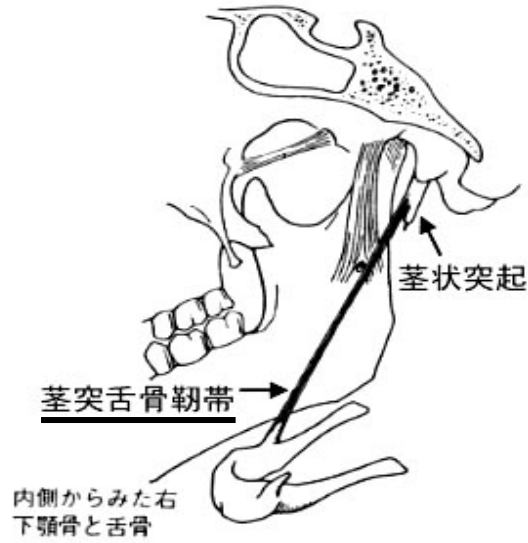

顎関節の構造



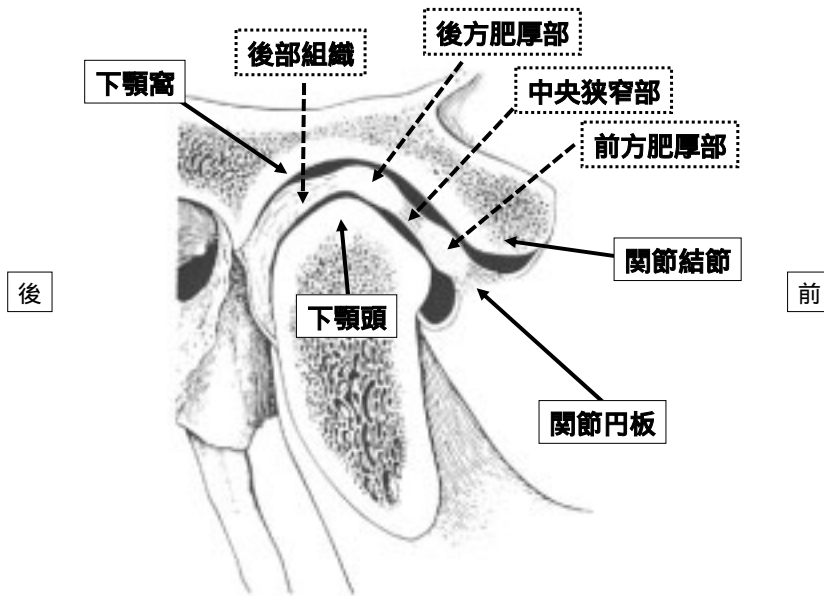

下顎頭の表層(組織像)



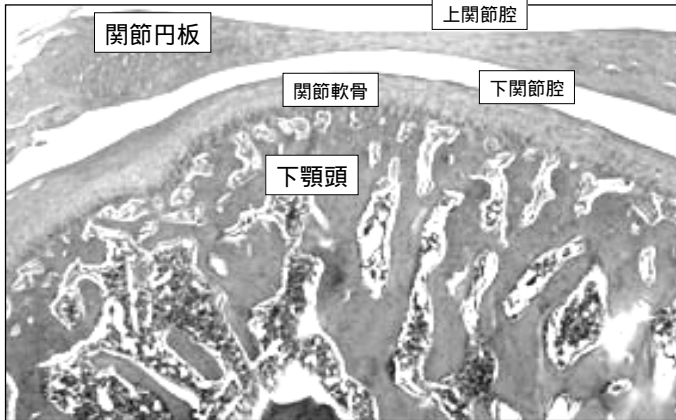

頭蓋の上面



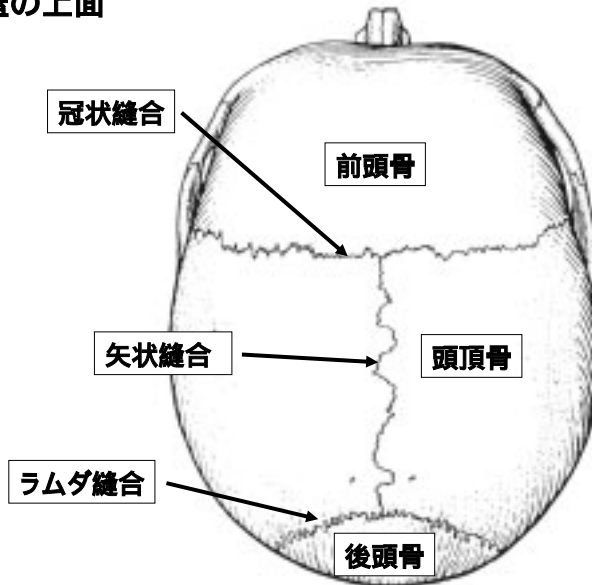

内頭蓋底



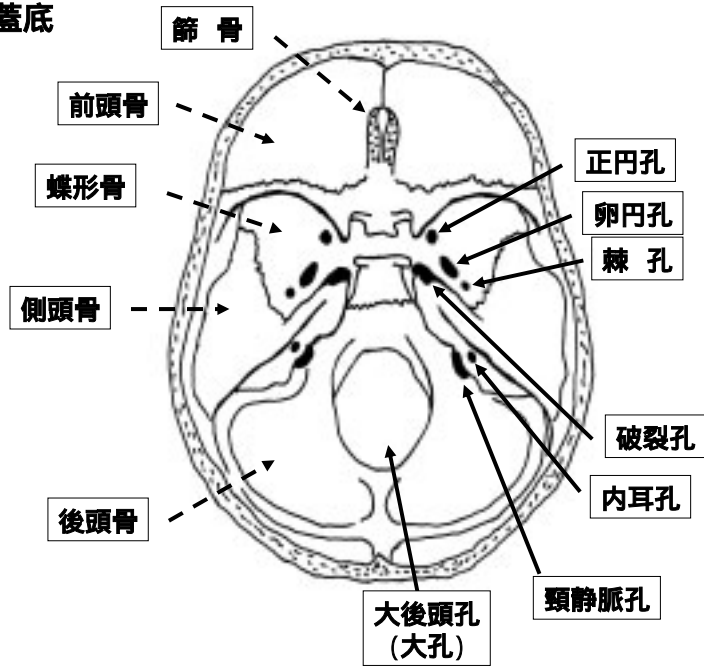

外頭蓋底



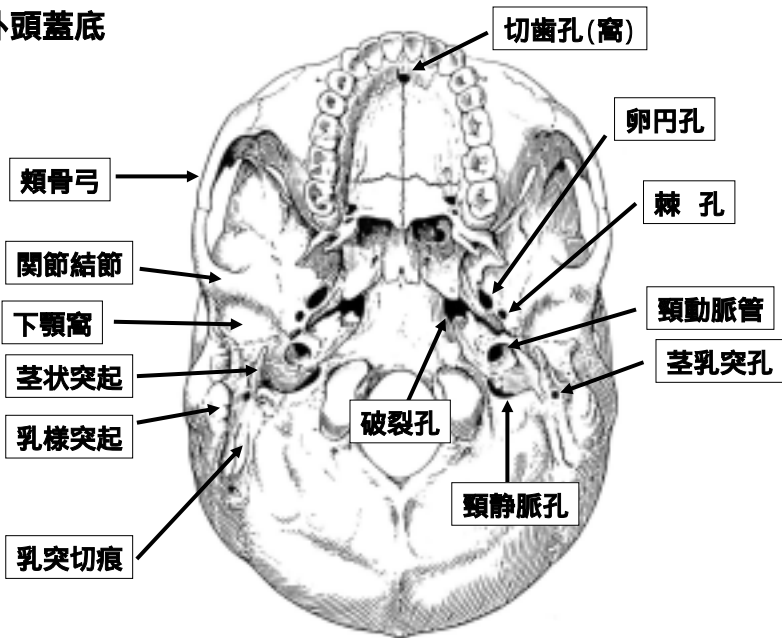

骨口蓋(上顎骨 + 口蓋骨)



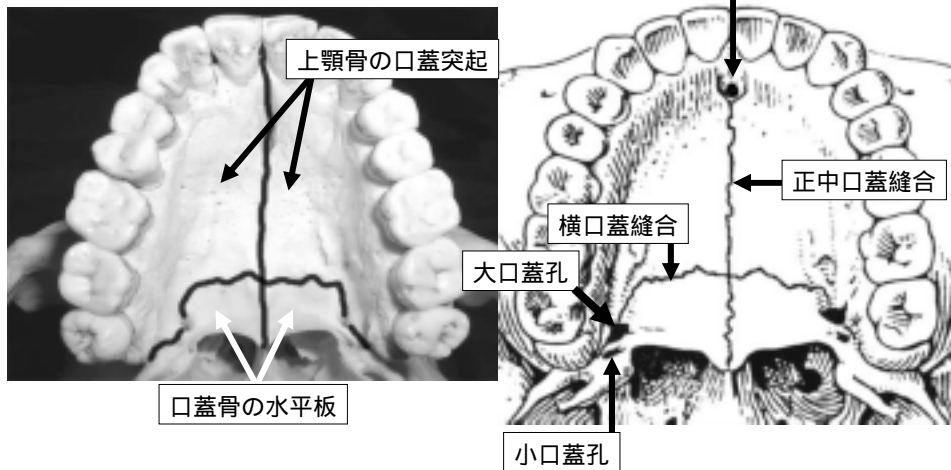

蝶形骨の後面



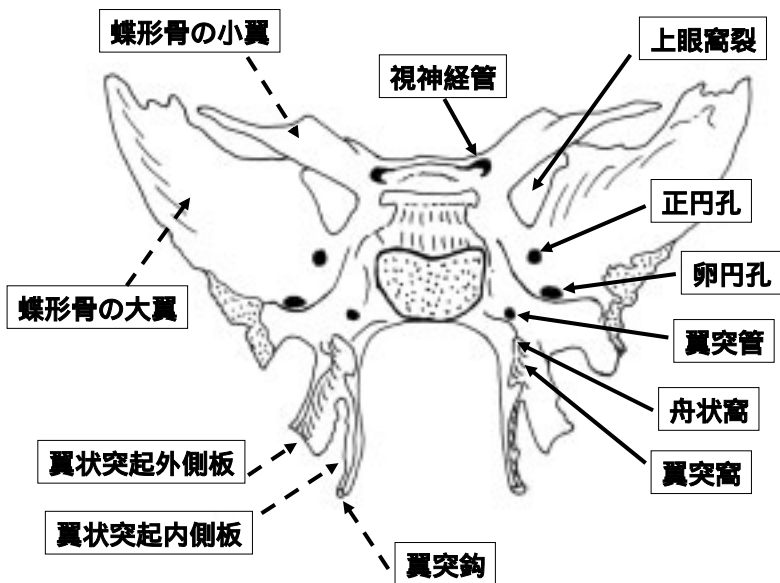

蝶形骨の上面



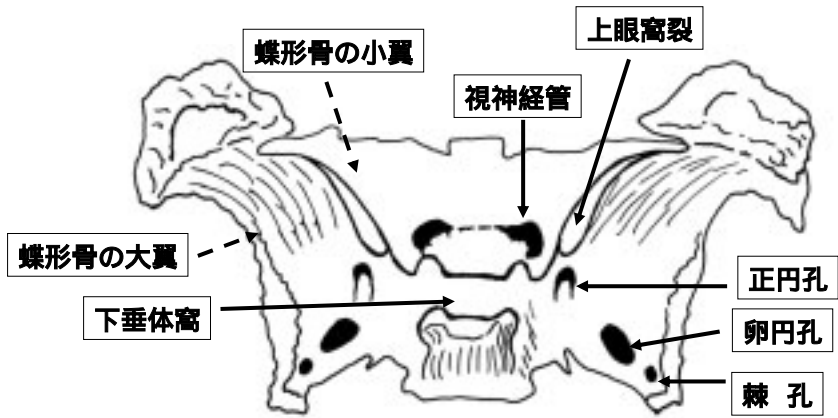

側頭骨の外側面



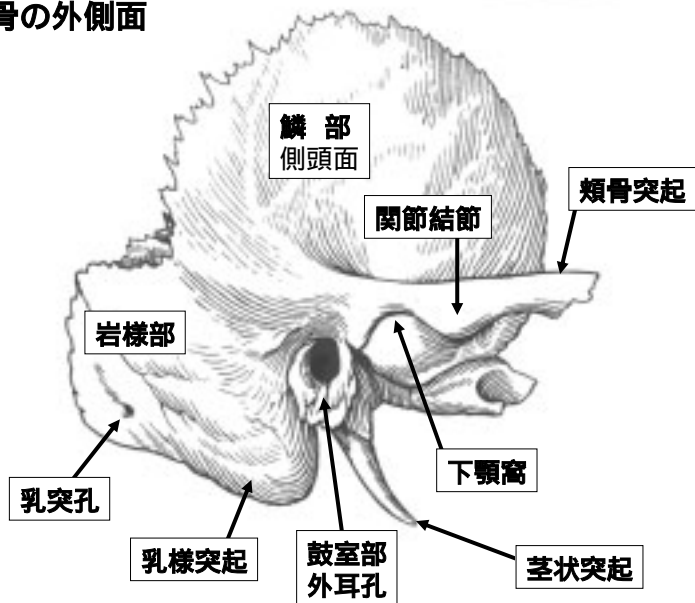

側頭骨の内側面



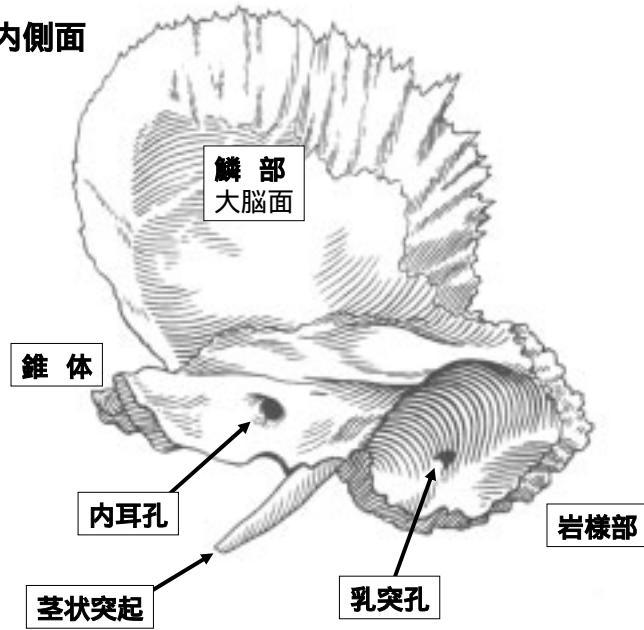

側頭骨の下面



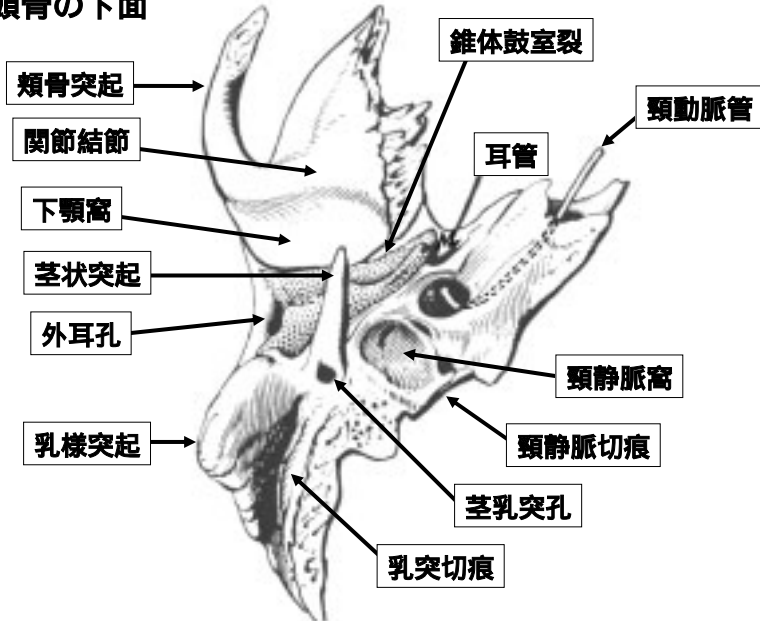

上顎骨(右側、前面)



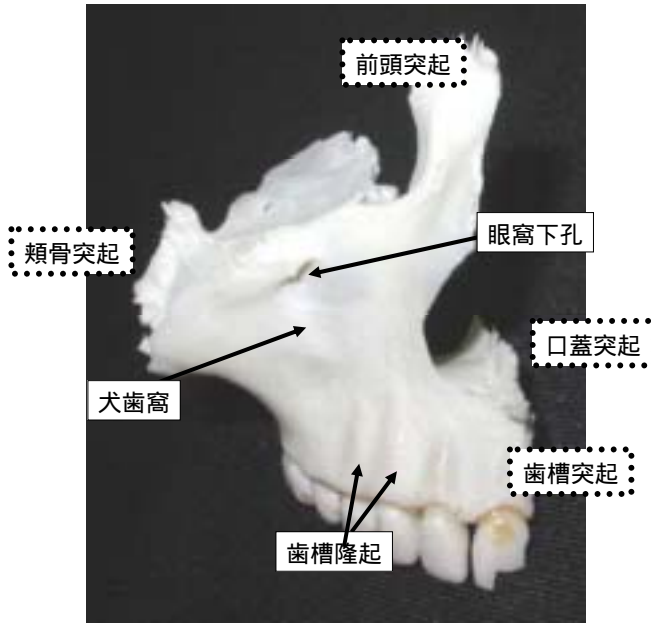

右側上顎骨の外側面



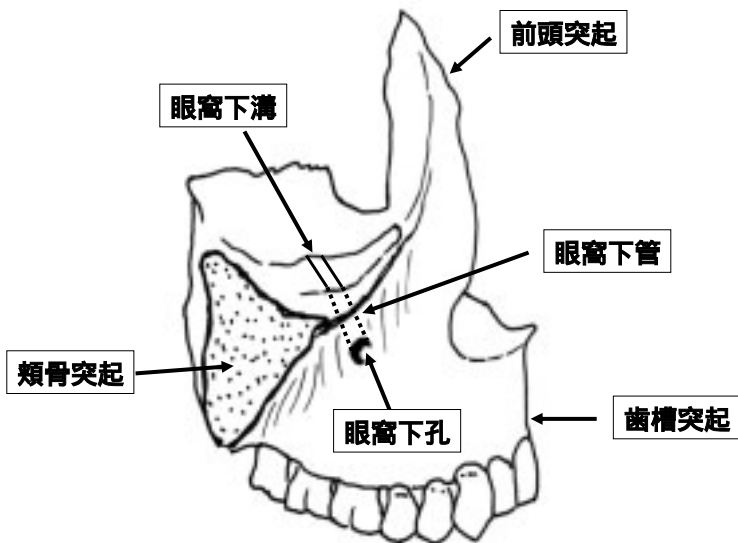

側頭下面(後面)



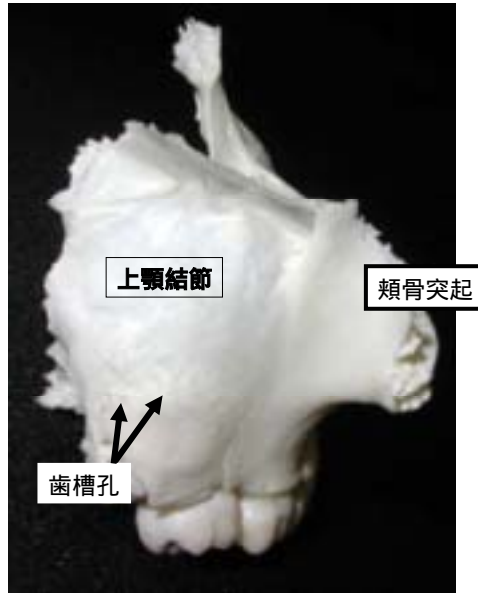

上顎骨(右側、內側面)

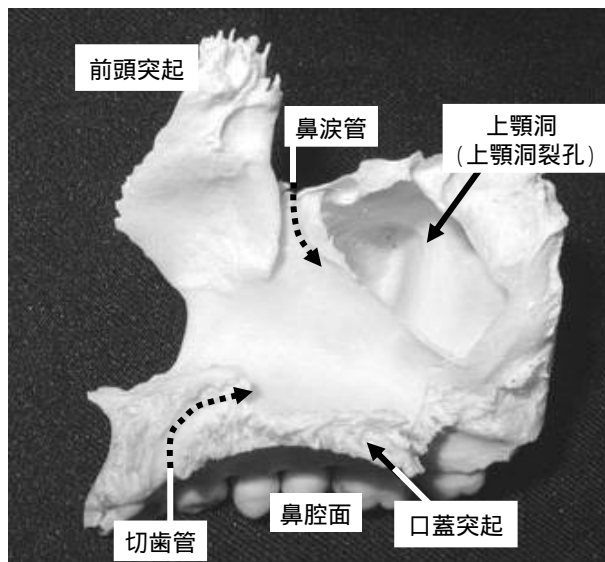

右側上顎骨の内側面

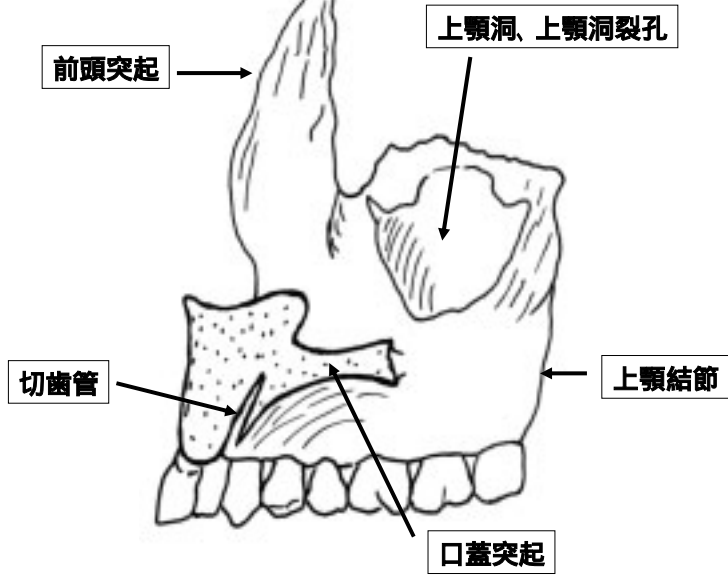

半月裂孔



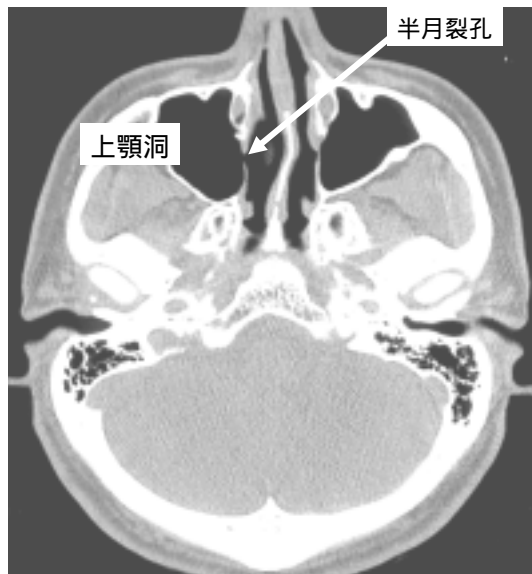

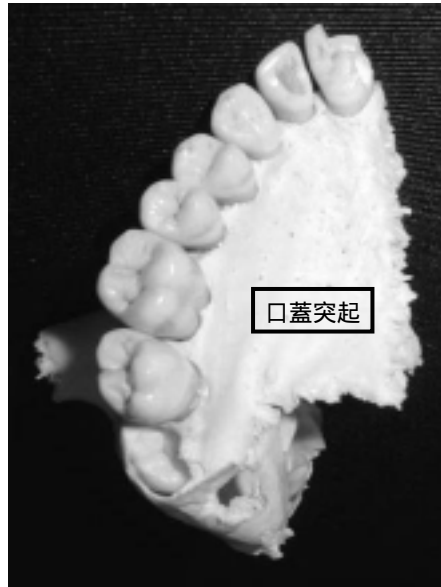

下顎骨

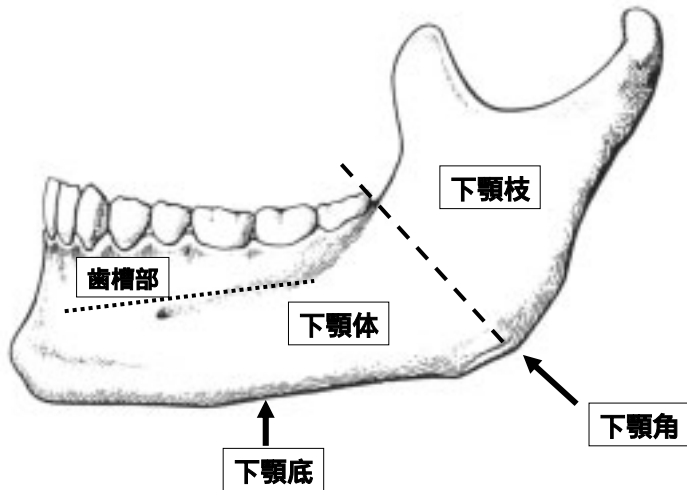

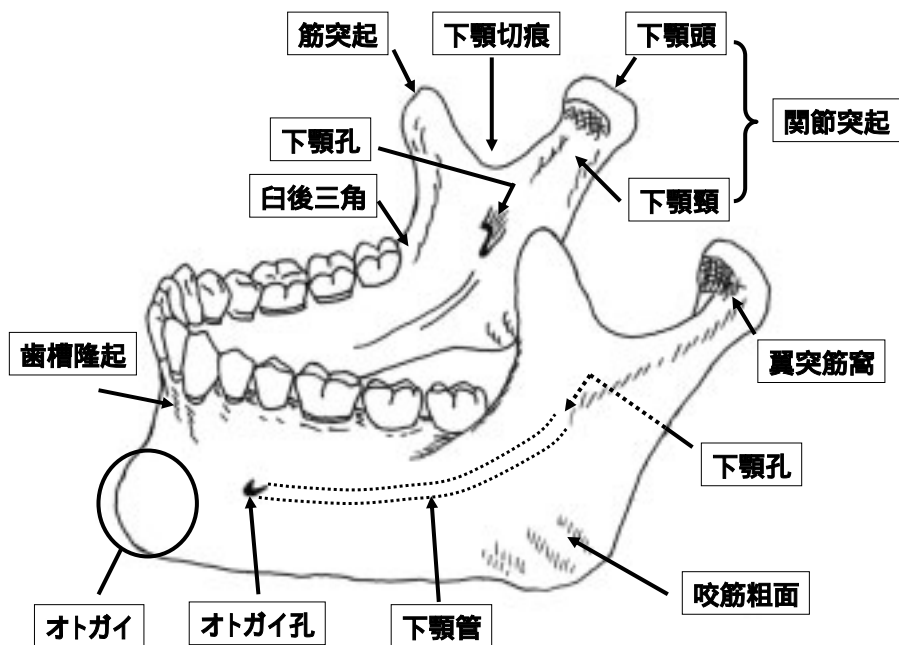

下顎体 外面



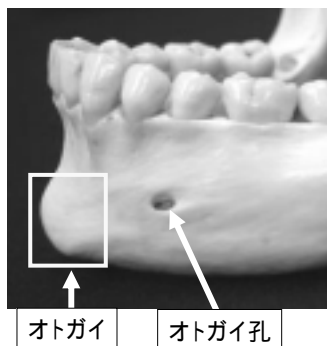

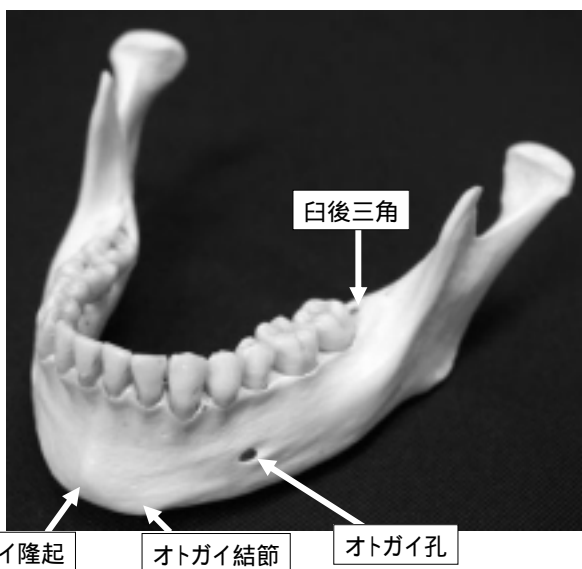

下顎骨の外側面



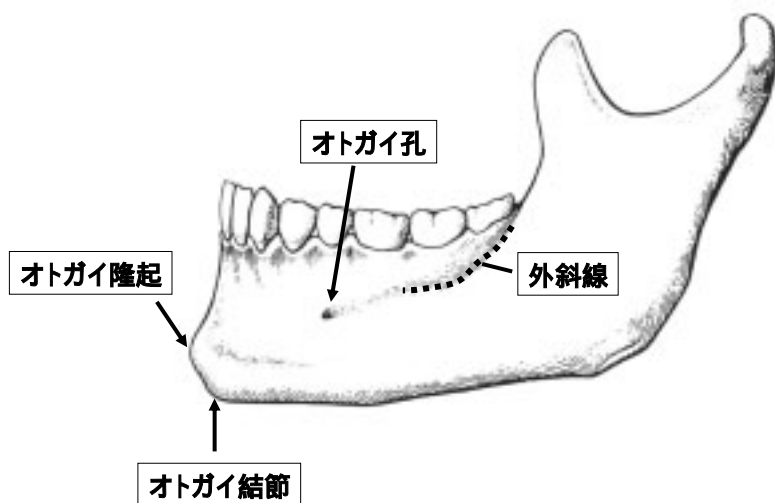

下顎枝 外面



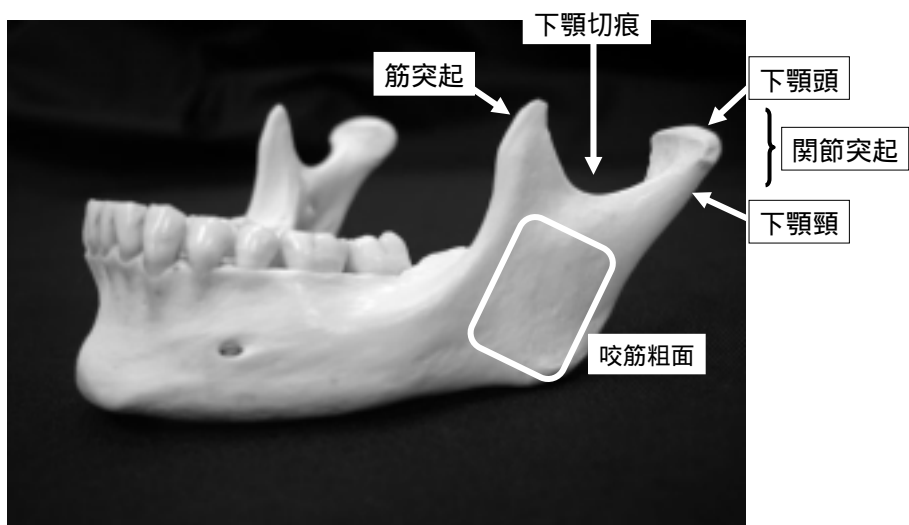

内側面(下顎骨の右側半)



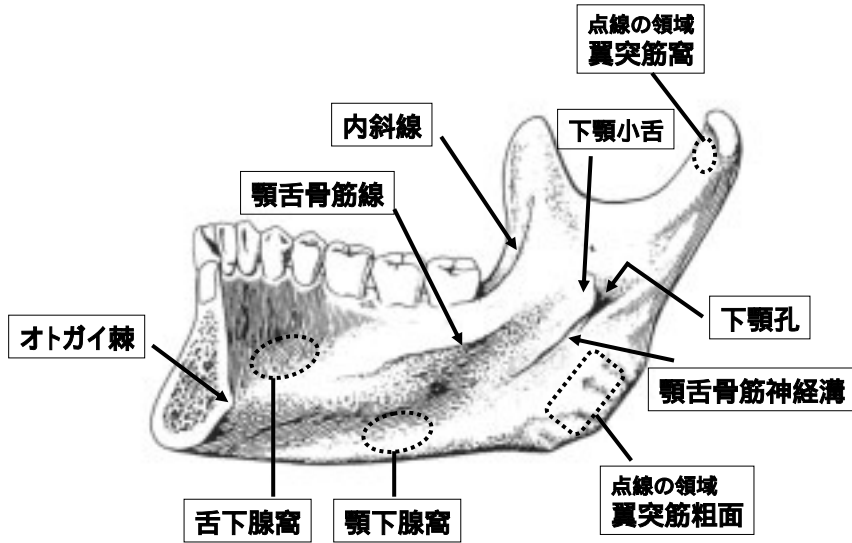

下顎骨の内面

